





Vestibular Paroxysmia: The Youtube Video

Jeremy Hornibrook, Department of Otolaryngology-Head and Neck Surgery Martin MacFarlane, Department of Neurosurgery Christchurch Hospital, Christchurch, New Zealand

"Lies, damn lies and statistics" (Mark Twain/Benjamin Disraeli)

Journal of Vestibular Research 27 (2017) 147–153 DOI:10.3233/VES-170616 IOS Press 147

Evaluation of vascular variations at cerebellopontine angle by 3D T2WI magnetic-resonance imaging in patients with vertigo

Fatma Beyazal Celiker^{a,*}, Engin Dursun^b, Metin Celiker^c, Tugba Durakoglugil^a, Mehmet Beyazal^a, Mehmet Fatih Inecikli^a, Abdulkadir Ozgur^b and Suat Terzi^b

"417 patients (178 with vertigo and 239 without vertigo) under going MRI for various clinical causes...assessed to study the presence of **vascular anomalies** at the CPA". Those admitted for "dizziness" who were **not** BPPV "were classified as having vertigo". NO USEFUL CORRELATION WITH SYMPTOMS.

^aDepartment of Radiology, Recep Tayyip Erdoğan University Faculty of Medicine, Rize, Turkey

^bDepartment of Otorhinolaryngology, Recep Tayyip Erdoğan University Rize Training and Research Hospital, Rize, Turkey

^cDepartment of Otorhinolaryngology, Recep Tayyip Erdoğan University Faculty of Medicine, Rize, Turkey

Journal of Vestibular Research 26 (2016) 409–415 DOI:10.3233/VES-160589 IOS Press

Vestibular paroxysmia: Diagnostic criteria

Michael Strupp^{a,*}, Jose A. Lopez-Escamez^b, Ji-Soo Kim^c, Dominik Straumann^d, Joanna C. Jen^e, John Carey^f, Alexandre Bisdorff^g and Thomas Brandt^a

^aDepartmentofNeurologyandGermanCenterforVertigoandBalanceDisorders,UniversityHospitalMunich,UniversityofMunich,
Germany^bOtologyandNeurotologyGroupCTS495,DepartmentofGenomicMedicine—CentreforGenomicsandOncologyResearch—
Pfizer/UniversidaddeGranada/JuntadeAndaluc´ıa(GENyO),PTS,GranadaandDepartmentofOtolaryngology,UniversityHospital
Granada,Spain^cDepartmentofNeurology,SeoulNationalUniversityCollegeofMedicine,SeoulNationalUniversityBundangHospital
,SouthKorea^dDepartmentofNeurology,UniversityHospitalZurich,UniversityofZurich,Switzerland^eDepartmentofNeurology&
Neurobiology,UniversityofCalifornia,LosAngeles,CA,USA^f DepartmentofOtorhinolaryngology,JohnsHopkinsUniversitySchoolo
fMedicine,Baltimore,USA^gDepartmentofNeurology,CentreHospitalierEmileMayrisch,Esch,Luxemburg



Symptoms from cranial nerve vascular compression can come and go

VESTIBULAR PAROXYSMIA OR EIGHTH NERVE MICROVASCULAR COMPRESSION SYNDROME

Jeremy Hornibrook Department of Otolaryngology-Head and Neck Surgery

Martin MacFarlane
Department of Neurosurgery
Christchurch Hospital, Christchurch,
New Zealand

Henk Verhoef Voice Commentary



Last patient with MRI in the Video

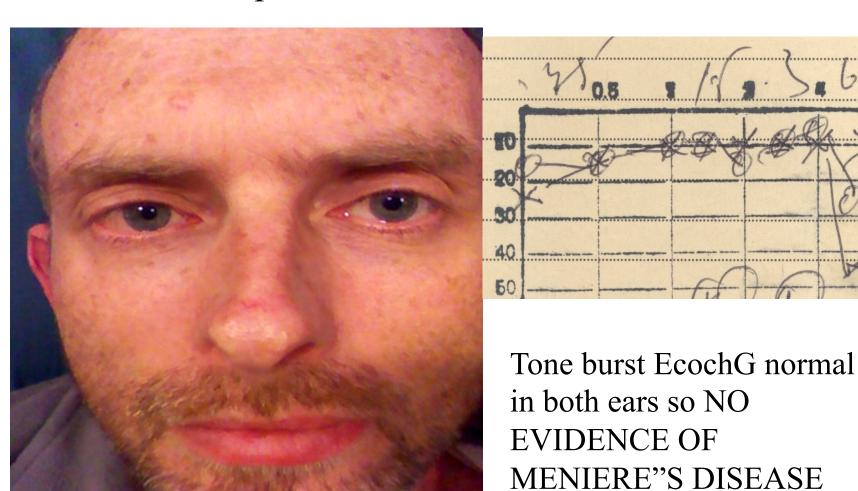

Self-recording of the second patient in the video: THE DIFFICULTIES!

